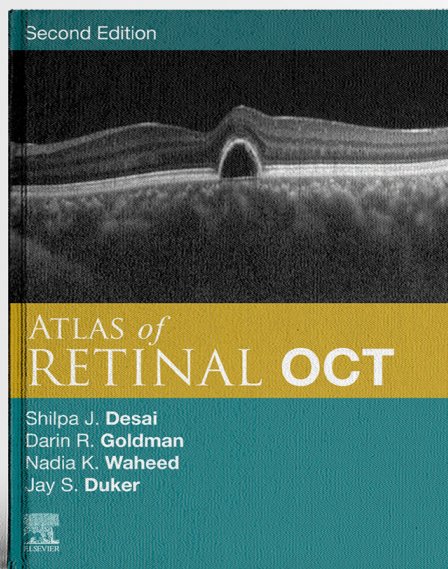




Peso	1 kg
Dimensiones	28 × 22 × 2 cm
Encuadernación	Tapa blanda
Páginas	272
Edición	2a edición
Año	2023
Autor	Jay S. Duker, Nadia K. Waheed
Editorial	Elsevier
ISBN	9780323930437
Idioma	Inglés

DESCRIPCIÓN DEL PRODUCTO

Unparalleled for aiding diagnosis of retinal disease and recording disease progression, Optical Coherence Tomography (OCT) remains one of the most significant advances in ophthalmology over the past 50 years. Atlas of Retinal OCT, 2nd Edition, provides expert guidance in making the most of this diagnostic tool with high-quality, oversized images that show precise detail and assist with rapid, accurate clinical decision making. Led by the same expert team of Drs. Jay S. Duker, Nadia K. Waheed, and Darin R. Goldman, and with the addition of new editor Dr. Shilpa J. Desai, this atlas remains your “go to reference source for OCT imaging of the retina. Now updated throughout to align with current practice, it covers a range of both common and rare disorders and presentations.

Puntos clave del libro Atlas of Retinal OCT 2nd Edition.

- Features more than 1,000 high-quality illustrations depicting the full spectrum of retinal diseases using OCT and OCTA scans, supported by clinical photos and ancillary imaging technologies.
- Contains new and updated image examples throughout—including new OCTA images with artifacts and key findings highlighted.
- Presents images as large as possible on the page with an abundance of arrows, pointers, and labels to guide you in pattern recognition and eliminate any uncertainty.

6.2.5 Disciform Scar

6.2.6 Retinal Pigment Epithelial Tear

6.2.7 Polypoidal Choroidal Vasculopathy

Section 7: Vitreomacular Interface Disorders

7.1 Vitreomacular Adhesion

7.2 Vitreomacular Traction

7.3 Full-Thickness Macular Hole

7.4 Lamellar Macular Hole

7.5 Epiretinal Membrane

Section 8: Central Serous Chorioretinopathy

8.1 Central Serous Chorioretinopathy

Section 9: Myopic Degenerative Maculopathies

9.1 Myopic Choroidal Neovascular Membrane

9.2 Myopic Macular Schisis

9.3 Dome-Shaped Macula

9.4 Posterior Staphyloma

Section 10: Hydroxychloroquine and Pentosan Toxicities

10.1 Hydroxychloroquine Toxicity

10.2 Pentosan Toxicity

Section 11: Vitelliform Macular Dystrophy

11.1 Vitelliform Dystrophy

Section 12: Macular Telangiectasia

12.1 Macular Telangiectasia

Section 13: Isolated Cystoid Macular Edema

13.1 Isolated Cystoid Macular Edema

Section 14: Other Disorders Affecting the Macular

14.1 Angioid Streaks

14.2 X-Linked Juvenile Retinoschisis

14.3 Oculocutaneous Albinism

14.4 Subretinal Perfluorocarbon

PART 3: VASOOCCLUSIVE DISORDERS

Section 15: Diabetic Retinopathy

15.1 Diabetic Macular Edema

15.2 Nonproliferative Diabetic Retinopathy

15.3 Proliferative Diabetic Retinopathy

Section 16: Retinal Venous Occlusive Disease

16.1 Branch Retinal Vein Occlusion

16.2 Central Retinal Vein Occlusion

Section 17: Retinal Arterial Occlusive Disease

17.1 Branch Retinal Artery Occlusion

17.2 Central Retinal Arterial Occlusion

PART 4: UVEITIS AND INFLAMMATORY DISORDERS

Section 18: Noninfectious Uveitis

18.1.1 Birdshot Retinochoroidopathy

18.1.2 Acute Posterior Multifocal Placoid Pigment Epitheliopathy

18.1.3 Multiple Evanescent White Dot Syndrome

18.1.4 Serpiginous Choroiditis

18.1.5 Multifocal Choroiditis and Panuveitis and Punctate Inner Choroidopathy

18.2 Vogt-Koyanagi-Harada Disease

18.3 Sympathetic Ophthalmia

Section 19: Infectious Uveitis

19.1 Toxoplasmic Chorioretinitis

19.2 Acute Syphilitic Posterior Placoid Chorioretinitis

19.3 Tuberculosis

19.4 Posterior Scleritis

19.5 Candida Chorioretinitis

19.6 Acute Retinal Necrosis Syndrome

PART 5: RETINAL AND CHOROIDAL TUMORS

Section 20: Choroidal Tumors

20.1 Choroidal Nevus

20.2 Choroidal Melanoma

20.3 Solitary Choroidal Hemangioma

Section 21: Retinal Tumors

21.1 Retinal Capillary Hemangioma

Section 22: Retinal Pigment Epithelium Tumors

22.1 Simple Hamartoma of the RPE

22.2 Combined Hamartoma of the Retina and RPE

Section 23: Metastatic Choroidal Tumors

23.1 Choroidal Metastases

PART 6: TRAUMA

Section 24: Mechanical Trauma

24.1 Valsalva Retinopathy

Section 25: Photic Maculopathy

25.1 Laser Maculopathy

25.2 Solar Maculopathy

PART 7: INHERITED RETINAL DEGENERATIONS

Section 26: Retinal Dystrophies

26.1 Retinitis Pigmentosa

- 26.2 Stargardt Disease
- 26.3 Best Disease
- 26.4 Cone Dystrophy
- 26.5 Malattia Leventinese (Doyme's Honeycomb Retinal Dystrophy)
- 26.6 Central Areolar Choroidal Dystrophy

PART 8: VITREOUS DISORDERS

- Section 27: Posterior Vitreous Detachment
- 27.1 Stages of Posterior Vitreous Detachment
- Section 28: Asteroid Hyalosis
- 28.1 Asteroid Hyalosis
- Section 29: Vitreous Hemorrhage
- 29.1 Vitreous Hemorrhage
- Section 30: Vitreous Inflammation
- 30.1 Vitreous Inflammation

PART 9: MISCELLANEOUS RETINAL DISORDERS

- Section 31: Peripheral Retinal Abnormalities
- 31.1 Tractional Retinal Detachment
- 31.2 Rhegmatogenous Retinal Detachment
- 31.3 Bullous Retinoschisis
- 31.4 Lattice Degeneration
- 31.5 Myelinated Nerve Fiber Layer