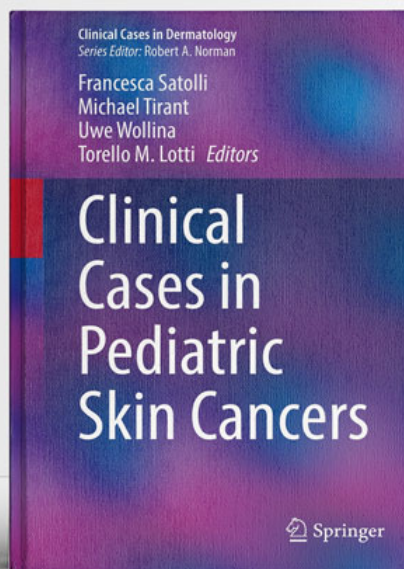




|                       |                   |
|-----------------------|-------------------|
| <b>Peso</b>           | 0.25 kg           |
| <b>Dimensiones</b>    | 15 × 23 × 1 cm    |
| <b>Encuadernación</b> | Tapa blanda       |
| <b>Páginas</b>        | 158               |
| <b>Año</b>            | 2022              |
| <b>Edición</b>        | 1era edición      |
| <b>Autor</b>          | Francesca Satolli |
| <b>Editorial</b>      | Springer          |
| <b>ISBN</b>           | 9783030936655     |

---

## DESCRIPCIÓN DEL PRODUCTO

This book is a concise practical guide designed to facilitate the clinical decision-making process in the management of pediatric skin cancers. Dermatologists, oncologists and general pediatricians who offer primary care to children must be knowledgeable in identifying and managing dermatological cancers, and this title provides insightful reviews of a number of common and rare dermatologic cases. Clinical cases are a key component in modern medical education, assisting the trainee or recertifying clinician to work through unusual scenarios using best practice techniques. Pediatric dermatology is a particularly important discipline in this regard since it is a highly visual subject requiring the reader to describe often very subtle differences in the presentation of patients and define accurately the diagnostic and management criteria on which to base their clinical decision-making.

Clinical Cases in Pediatric Skin Cancers concisely covers how to approach diagnosing and managing skin cancers in pediatric patients. Each chapter focuses on a particular case and emphasizes how to make an appropriate choice when deciding which diagnostic tool or management strategy would be most suitable. Potential complications are detailed and management tips provided to enable the reader to develop a deep understanding of how approach the care of these patients within their day-to-day clinical practice. This book therefore represents an ideal up-to-date resource for all practitioners who encounter these cases as part of their everyday practice.

**Índice de Clinical Cases in Pediatric Skin Cancers 1st edition**

1. A Baby with Uniform Papules
2. A Boy with a Slow, Painless Nodule and Blister on the Back of His Neck
3. A Boy with Recurrent Erythema and Blisters
4. A Case of Ulcerated Hemangioma
5. A Case of Unusual Erythematous and Desquamative Skin Disorders in a Child
6. A Complex Skin Disease
7. A Congenital Lesion of the Scalp with an Unusual Shape
8. A Female Patient with Brown Ulcerated Papule
9. A Firm Lump of the Eyebrow
10. A Girl with Erythema all Over the Body
11. A Girl with Prethoracic Subcutaneous Nodule
12. A Newborn Girl with Blisters
13. A Nodular Lesion with Blue Hue on the Lower Leg
14. A Pediatric Case Presenting with Poikiloderma
15. A Rare Variant of Penile Disease
16. A Red Nodule in a Girl
17. A Yellowish-Orange Nodule of the Chest
19. A Young Man with Clubbed Fingers and Toes
19. An Enlarging Eczematous Patch of the Hip
20. Basal Cell Carcinoma in Young Patient
21. Centrofacial Lentiginosis
22. Disabling Pansclerotic Morphea of Childhood
23. Giant Squamous Cell Carcinoma in Xeroderma Pigmentosum
24. Linear Lesion on the Scrotum
25. Multiple Hyperpigmentation on the Face
26. Perianal Vegetations in a 1-Year-Old Child
27. Periocular Squamous Cell Carcinoma in a Child with Xeroderma Pigmentosum
28. Recurrent Vulvar Rashes in a Girl
29. Scattered Pigmented Papules in an Infant
30. The Wrinkled Part of the Whole Body Is Black in a Boy
31. Tiny Hyperpigmented Macule on Lower Lip
32. Xeroderma Pigmentosum with Cutaneous Malignancy

[Más de Dermatología »](#)

[Síguenos en Facebook »](#)