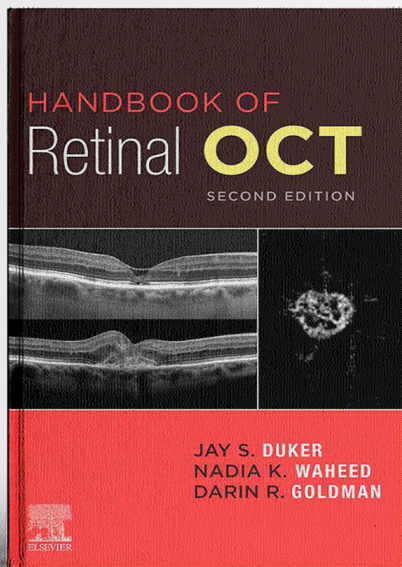




Peso	0.5 kg
Dimensiones	23 × 16 × 2 cm
Encuadernación	Tapa blanda
Páginas	272
Edición	2a edición
Año	2023
Autor	Jay S. Duker, Nadia K. Waheed
Editorial	Elsevier
ISBN	9780323757720
Idioma	Inglés

DESCRIPCIÓN DEL PRODUCTO

Arguably the most important ancillary test available to ophthalmologists worldwide, optical coherence tomography (OCT) has revolutionized the field, and now includes angiographic evaluations (OCTA) that provide vascular flow data without eye injection. Handbook of Retinal OCT is an easy-to-use, high-yield guide to both OCT and OCTA imaging for practitioners at any stage of their career. Highly templated, concise, and portable, this revised edition helps you master the latest imaging methods used to evaluate retinal disease, uveitis, and optic nerve disorders.

Puntos clave del libro Handbook of Retinal OCT 2nd Edition

- Helps all health professionals with an interest in OCT to better and more quickly interpret OCT imaging, offering quick, highly visual guidance for evaluating age-related macular degeneration, diabetic retinopathy, retinal vein occlusion, and much more.
- Provides quick answers with bulleted, templated chapters, each focused on one specific diagnosis or group of diagnoses with a particular OCT appearance.
- Demonstrates how the full spectrum of diseases presents through approximately 400 illustrations, including the highest-quality spectral-domain OCT images available and more than 50 new OCTA images.
- Includes five new chapters covering optic nerve disease with retinal findings, pachychoroid diseases, paracentral

acute middle maculopathy (PAMM), auto-immune retinopathies, and primary uveal lymphoma.

- Offers clear visual guidance on image patterns with multiple arrows and labels throughout to highlight key details of each disease.
- Enhanced eBook version included with purchase. Your enhanced eBook allows you to access bonus images plus all of the text, figures, and references from the book on a variety of devices.

[» Más libros de Oftalmología](#)

[» Más libros de Retina](#)

[» Síguenos en Facebook](#)

Índice del libro Handbook of Retinal OCT 2nd Edition

Part 1: Introduction to OCT

Section 1: OCT: What It Is

1.1 Scanning Principles

1.2 Basic Scan Patterns and OCT Output

Section 2: Data and Interpretation

2.1 OCT Interpretation

Section 3: OCT Artifacts

3.1 Artifacts on SD-OCT and OCTA

Section 4: Normal Retinal Anatomy and Basic Pathologic Appearances

4.1 Normal Retinal Anatomy and Basic Pathologic Appearances

Part 2: Optic Nerve Disorders

Section 5: Optic Nerve Disorders

5.1 Basic Optic Nerve Scan Patterns and Output

Part 3: Macular Disorders

Section 6: Dry Age-Related Macular Degeneration

6.1 Dry Age-Related Macular Degeneration

Section 7: Wet Age-Related Macular Degeneration

7.1 Wet Age-Related Macular Degeneration

Section 8: Macular Pathology Associated with Myopia

8.1 Posterior Staphyloma

8.2 Myopic Choroidal Neovascular Membrane

8.3 Myopic Macular Schisis

8.4 Dome-Shaped Macula

8.5 Myopic Tractional Retinal Detachment

Section 9: Vitreomacular Interface Disorders

9.1 Pachychoroid Syndromes

9.2 Vitreomacular Adhesion and Vitreomacular Traction

9.3 Full Thickness Macular Hole

9.4 Lamellar Macular Hole (LMH)

9.5 Epiretinal Membrane

Section 10: Miscellaneous Causes of Macular Edema

10.1 Postoperative Cystoid Macular Edema

10.2 Macular Telangiectasia

10.3 Uveitis

Section 11: Miscellaneous Macular Disorders

11.1 Central Serous Chorioretinopathy

11.2 Hydroxychloroquine Toxicity

11.3 Pattern Dystrophy

11.4 Oculocutaneous Albinism

11.5 Subretinal Perfluorocarbon

11.6 X-linked Juvenile Retinoschisis

Part 4: Vaso-Occlusive Disorders

Section 12: Diabetic Retinopathy

12.1 Non-proliferative Diabetic Retinopathy

12.2 Nonproliferative Diabetic Retinopathy with Macular Edema

12.3 Proliferative Diabetic Retinopathy

Section 13: Retinal Vein Occlusion

13.1 Branch Retinal Vein Occlusion (BRVO)

13.2 Central Retinal Vein Occlusion (CRVO)

Section 14: Retinal Artery Occlusion

14.1 Branch Retinal Artery Occlusion

14.2 Central Retinal Artery Occlusion

14.3 Cilioretinal Artery Occlusion

14.4 Paracentral Acute Middle Maculopathy

Part 5: Inherited Retinal Degenerations

Section 15: Inherited Retinal Degenerations

15.1 Retinitis Pigmentosa

15.2 Stargardt Disease

15.3 Best Disease

15.4 Cone Dystrophy

Part 6: Uveitis and Inflammatory Diseases

Section 16: Posterior Non-Infectious Uveitis

16.1 Multifocal Choroiditis

16.2 Birdshot Chorioretinopathy

16.3 Serpiginous Choroiditis

16.4 Vogt-Koyanagi-Harada Disease

16.5 Sympathetic Ophthalmia

16.6 Posterior Scleritis

Section 17: Posterior Infection Uveitis

17.1 Toxoplasma Chorioretinitis

17.2 Tuberculosis

17.3 Acute Syphilitic Posterior Placoid Chorioretinitis

17.4 Candida Albicans Endogenous Endophthalmitis

17.5 Acute Retinal Necrosis Syndrome

Part 7: Trauma

Section 18: Physical Trauma

18.1 Commotio Retinae

18.2 Choroidal Rupture and Subretinal Hemorrhage

18.3 Valsalva Retinopathy

Section 19: Photothermal, Photomechanical, and Photochemical Trauma

19.1 Laser Injury (Photothermal and Photomechanical)

19.2 Solar Maculopathy

Part 8: Tumors

Section 20: Choroidal Tumors

20.1 Choroidal Nevus

20.2 Choroidal Melanoma

20.3 Choroidal Hemangioma

Section 21: Retinal Tumors

21.1 Retinal Capillary Hemangioma

21.2 Retinoblastoma

Section 22: Other Tumors

22.1 Metastatic Choroidal Tumor

22.2 Vitreoretinal Lymphoma

22.3 Primary Uveal Lymphoma

Part 9: Peripheral Retinal Abnormalities

Section 23: Retinal Detachment

23.1 Retinal Detachment

Section 24: Retinoschisis

24.1 Retinoschisis

Section 25: Peripheral Lattice Degeneration

25.1 Peripheral Lattice Degeneration