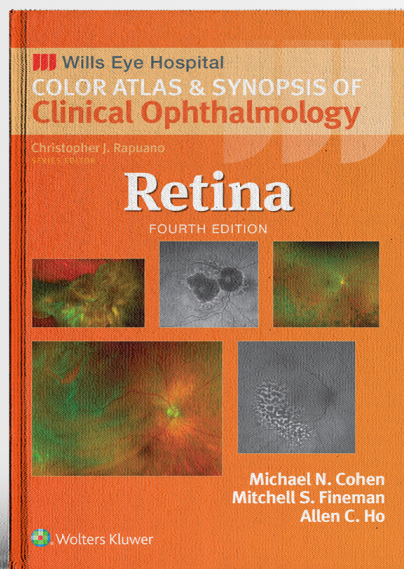




Peso	0.8 kg
Dimensiones	23 × 15 × 3 cm
Encuadernación	Tapa blanda
Páginas	480
Edición	4a edición
Año	2024
Autor	Mitchell S. Fineman
Editorial	Wolters Kluwer
ISBN	9781975215149
Idioma	Inglés

DESCRIPCIÓN DEL PRODUCTO

Developed at Philadelphia's world-renowned Wills Eye Hospital, the Color Atlas and Synopsis of Clinical Ophthalmology series covers the most clinically relevant aspects of ophthalmology in a highly visual, easy-to-use format. Vibrant, full-color photos and a consistent outline structure present a succinct, high-yield approach to the seven topics covered by this popular series: Cornea, Retina, Glaucoma, Oculoplastics, Neuro-Ophthalmology, Pediatrics, and Uveitis. This in-depth, focused approach makes each volume an excellent companion to the larger Wills Eye Manual as well as a practical stand-alone reference for students, residents, and practitioners in every area of ophthalmology.

Puntos clave del libro Retina 4th Edition.

- The updated Retina volume includes:
 - Expert, state-of-the-art guidance on the diagnosis and management of vitreoretinal diseases, ideal for practicing ophthalmologists, retinal specialists, fellows, and residents
 - More than 400 high-quality images, including higher resolution spectral domain OCTs, high resolution digital fundus photos, and widefield imaging
- An easy-to-use format that covers Epidemiology and Etiology, History, Physical Examination, Differential

Diagnosis, Laboratory and Special Examinations, Diagnosis, Prognosis, and Management

» [Más libros de Oftalmología](#)

» [Más libros de Retina](#)

» [Síguenos en Facebook](#)

Índice del libro Retina 4th Edition

Dedication

Editors

Contributors

About the Series

Preface

Acknowledgments

Chapter 1 Age-Related Macular Degeneration

Introduction

Nonexudative Age-Related Macular Degeneration

Neovascular Age-Related Macular Degeneration

Chapter 2 Macular Diseases

Macular Epiretinal Membrane

Idiopathic Macular Hole

Disorders of the Vitreomacular Interface

Vitreomacular Adhesion

Vitreomacular Traction

Cystoid Macular Edema

Polypoidal Choroidal Vasculopathy

Degenerative Myopia

Angioid Streaks

Central Serous Retinopathy

Choroidal Folds

Hypotony Maculopathy

Chapter 3 Diabetic Retinopathy

Diabetic Retinopathy

Nonproliferative Diabetic Retinopathy

Proliferative Diabetic Retinopathy

Diabetic Papillopathy

Chapter 4 Retinal Vascular Disease

Cotton-Wool Spots

Hypertensive Retinopathy
Cilioretinal Artery Obstruction (Occlusion)
Branch Retinal Artery Obstruction (Occlusion)
Central Retinal Artery Obstruction (Occlusion)
Acute Ophthalmic Artery Obstruction (Occlusion)
Combined Central Retinal Artery and Vein Obstruction (Occlusion)
Ocular Ischemic Syndrome
Branch Retinal Vein Obstruction (Occlusion)
Central Retinal Vein Obstruction (Occlusion)
Retinal Arterial Macroaneurysm
Idiopathic Juxtafoveal (Parafoveal) Telangiectasis
Sickle Cell Retinopathy
Radiation Retinopathy
Lipemia Retinalis

Chapter 5 Retinal Degenerations and Dystrophies

Best Disease
Cone Dystrophy
Pattern Dystrophy
Stargardt Disease
Choroideremia
Gyrate Atrophy
Congenital Stationary Night Blindness
Fundus Albipunctatus
Oguchi Disease
Albinism
Retinitis Pigmentosa
Systemic Diseases Associated With Retinitis Pigmentosa
Carcinoma-Associated Retinopathy Syndrome

Chapter 6 Retinal and Choroidal Tumors

Astrocytic Hamartoma
Retinoblastoma
Retinal Capillary Hemangioblastoma
Retinal Cavernous Hemangioma
Congenital Hypertrophy of the Retinal Pigment Epithelium
Combined Hamartoma of the Retina and Retinal Pigment Epithelium
Choroidal Nevus
Choroidal Melanoma
Optic Disc Melanocytoma
Choroidal Melanocytoma
Choroidal Metastasis
Choroidal Hemangioma

Primary Vitreoretinal Lymphoma

Choroidal Lymphoma

Choroidal Osteoma

Choroidal Granuloma

Vasoproliferative Retinal Tumor

Chapter 7 Congenital and Pediatric Retinal Diseases

Retinopathy of Prematurity

Incontinentia Pigmenti

Familial Exudative Vitreoretinopathy

Coats Disease

Chorioretinal Coloboma

Persistent Fetal Vasculature

X-Linked Retinoschisis

Leber Congenital Amaurosis

Chapter 8 Traumatic and Toxic Retinopathies

Comotio Retinae

Choroidal Rupture

Avulsed Vitreous Base

Solar Maculopathy

Valsalva Retinopathy

Shaken Baby Syndrome

Terson Syndrome

Purtscher Retinopathy

Traumatic Macular Hole

Chorioretinitis Sclopetaria

Intraocular Foreign Body

Dislocated Lens

Talc Retinopathy

Chloroquine or Hydroxy-Chloroquine Retinopathy

Thioridazine Retinopathy

Pentosan Polysulfate Sodium Maculopathy

Mitogen-Activated Protein Kinase Inhibitor-Associated Retinopathy

Ocular Decompression Retinopathy

Chapter 9 Peripheral Retinal Disease

Retinal Break or Tear

Rhegmatogenous Retinal Detachment

Proliferative Vitreoretinopathy

Lattice Degeneration

Vitreoretinal Tuft and Meridional Fold

Cobblestone Degeneration

Peripheral Grouped Pigmentation

Degenerative Retinoschisis
Exudative Retinal Detachment
Choroidal Detachment